## EVOLVING MEDICAL PRACTICE

Special Issue on Rheumatology Guest Editor: Alexandra Balbir-Gurman, M.D.

# Atypical Femur Fractures in Patients Treated with Bisphosphonates: Identification, Management, and Prevention

Judith Sarah Bubbear, M.D., F.R.C.P.\*

Department of Rheumatology, Whipps Cross University Hospital, Barts Health NHS Trust, London, UK

## ABST RACT

Osteoporosis is a common condition with significant health care costs. First-line therapy is with bisphosphonates, which have proven anti-fracture efficacy. Around 10 years after the introduction of bisphosphonates reports began to be published of atypical femoral fractures (AFFs) that may be associated with this therapy. These fractures are associated with significant morbidity although lower mortality than the more common osteoporotic neck-of-femur fractures. A case definition has been described to allow identification of this class of fracture. Further work has established a high relativerisk of AFFs in patients treated with bisphosphonates, but a low absolute risk in comparison to that of osteoporotic fractures. Proposed pathological mechanisms include low bone turnover states leading to stress/insufficiency fractures. Clinicians should be aware of the risk of AFFs and in particular the high rate of prodromal thigh/groin pain that warrants investigation in a patient receiving a bisphosphonate. If an incomplete fracture is diagnosed then bisphosphonate therapy needs to be stopped and prophylactic surgery may be considered. Due to these rare side effects patients on bisphosphonates require regular review, and this is particularly advised after 5 years of oral or 3 years of intravenous therapy.

KEY WORDS: A typical femoral fracture, bisphosphonate, drug holiday, osteoporosis

**Abbreviations:** AFF, a typical fem oral fracture; ASBMR, American Society of Bone and Mineral Research; BP, bisph osphonate; CT, computerized tom ography; MRI, magnetic resonance imaging; NOGG, National Osteoporosis Guideline Group (UK); TPD, teriparatide.

**Citation:** Bubbear JS. A typical Fem ur Fractures in Patients Treated with Bisphosphonates: Identification, Management, and Prevention. Rambam Maimonides Med J 2016;7 (4):e0032. doi:10.5041/RMMJ.10259 Review

**Copy right:** © 2 016 Bubbear. This is an open-access article. All its content, *except where otherwise noted*, is distributed under the terms of the Creative Commons Attribution License (http://creativecommons.org/licenses/by/3.0), which permits unrestricted use, distribution, and reproduction in any medium, provided the original work is properly cited.

Conflict of interest: The author has received speaker fees from Internis Pharmaceuticals, Eli Lilly, and Amgen.

\* E-mail: judith.bubbear@bartshealth.nhs.uk

1

#### BACKGROUND

Osteoporosis is a skeletal disorder characterized by compromised bone strength predisposing to an increased risk of fracture.1 It is common with an increasing prevalence with age and a greater incidence in post-menopausal women than in men. In 2010 the prevalence in the 27 countries of the EU was approximately 27.6 million.<sup>2</sup> In the United States 10 million people over the age of 50 have osteoporosis.3 The consequence of osteoporosis is fragility fractures that cause significant morbidity as well as mortality. Worldwide there is a fracture almost every 3 seconds, resulting in 8.9 million fractures annually; 1 in 3 women and 1 in 5 older men will suffer a fragility fracture after the age of 50 with a financial burden that is comparable to other chronic conditions such as asthma, hypertensive heart disease, or rheumatoid arthritis.

The bisphosphonates (BP) are analogues of inorganic pyrophosphate. Bisphosphonates act by inhibiting osteoclast activity and thereby inhibit bone resorption. These drugs are commonly prescribed for osteoporosis and have been shown in good-quality randomized controlled trials to reduce the risk of fragility fractures at vertebral, non-vertebral, and hip sites (Table 1). These studies are mostly of 3-4 years' duration and show fracture reduction rates of 40%-70% in vertebral fractures, 15%-39% in non-vertebral fractures, and 20%-50% in hip fractures. 4-7 On the basis of this evidence, BPs are considered first-line therapy for patients requiring treatment for osteoporosis and are also used in other conditions such as Paget's disease of bone, malignancies involving bone, and tumor-induced hypercalcemia. In addition to the anti-fracture efficacy a reduction in mortality has also been

reported in patients treated with intravenous BP following a hip fracture.<sup>8</sup>

The first report of a possible link between BP use and "atypical fractures" of the femoral shaft was published by Odvina et al. in 2005.9 They reported nine patients who had sustained non-traumatic nonvertebral fractures whilst taking alendronate. Some patients were also taking estrogen and/or glucocorticoids. After this report followed many other case reports of similar fractures. There was often little or no trauma involved in these fractures, and over 70% were preceded by thigh or groin pain.<sup>10</sup>

These cases caused great anxiety for patients and clinicians alike, and therefore the American Society of Bone and Mineral Research (ASBMR) conveneda taskforce in 2009 to investigate this area and examine the evidence in a systematic manner.<sup>10</sup> They repeated this in 2013, publishing an updated report.<sup>11</sup>

### **CASE DEFINITION**

The ASBMR task force reviewed and summarized the available evidence, and this has led to the agreement of a case definition of an atypical femoral fracture (AFF). The aim of this was to identify AFFs as distinct from typical neck-of-femur fractures that are seen with osteoporosis, and femoral shaft fractures that are seen with high-trauma injuries. With a case definition having been established, this has guided ongoing research and aided identification of this cohort of patients.

It is worthy of note that there are cases of AFF in all case series in individuals who have not been exposed to bisphosphonates.<sup>12</sup>

Drug	Vertebral Fracture	Non-Vertebral Fracture	Hip Fracture
Alendronate	Α	Α	Α
Ibandronate	А	A*	NAE
Risedronate	А	А	А
Zoledronic acid	А	А	А
Denosumab	А	А	А

Table 1. Anti-Fracture Efficacy of Anti-Resorptive Treatments for Postmenopausal Women with Osteoporosis when Given with Calcium and Vitamin D.

\* Subsets of patients only (post hoc analysis).

A, anti-fracture efficacy; NAE, not adequately evaluated.

The classification of a femoral fracture as an AFF specifically excludes high-trauma fractures, fractures of the neck of femur, intertrochanteric fractures with subtrochanteric spiral extension, and pathological fractures associated with primary or secondary metastatic bone disease or other metabolic bone diseases. The case definition was honed in the 2013 ASBMR report to clarify features that distinguish AFFs from ordinary osteoporotic fractures of the femur. A diagnosis relies on having a least four of five major features, with the major features being: minimal trauma, fracture originates laterally and is transverse, complete fractures may have medial spike, incomplete only involve lateral cortex, the fracture is non-comminuted or minimally comminuted, and the presence of localized periosteal or endosteal thickening of the lateral cortex ("beaking" or "flaring"). There are associated minor features, none of which was required to make a diagnosis, but which have been associated with AFFs. Localized periosteal ("beaking" or "flaring") or endosteal thickening of the lateral cortex at the fracture site was added to the case definition 2013 as that had recently been reported. See Table 2 for case definition.

## EPIDEMIOLOGY

The best-quality epidemiological evidence comes from studies with radiographic adjudication of the fractures as definite AFFs. Relative risk of BP use in AFF is very variable in different studies, ranging between 2- and 128-fold.<sup>13,14</sup> However, the absolute risk is much lower. Again, this varies between studies, but ranges between 3.2 and 50 cases per 100,000 person years.<sup>15,16</sup> A recent systematic review has reported an adjusted odds ratio of 2.71 for subtrochanteric fractures in patients taking bisphosphonates.<sup>17</sup>

Some but not all studies suggest an increase in incidence with duration of therapy—e.g. one study reported an increase in age-adjusted incidence from

Table 2. The American Society for Bone and Mineral Research Task Force 2013 Revised Case Definition of Atypical Femoral Fractures.

### **ASBMR:** Definition of AFF

To satisfy the case definition of AFF, the fracture must be located along the femoral diaphysis from just distal to the lesser trochanter to just proximal to the supracondylar flare

In addition, at least four of five major features must be present; none of the minor features is required, but they have sometimes been associated with these fractures

#### Major Features

- Minimal trauma
- Fracture originates laterally and is transverse
- Complete fractures may have medial spike; incomplete only involve lateral cortex
- Non-comminuted or minimally comminuted
- Localized periosteal or endosteal thickening of the lateral cortex ("beaking" or "flaring")

#### **Minor Features**

- Generalized increase in cortical thickness of femoral diaphyses
- Unilateral or bilateral prodromal symptoms-dull ache in groin or thigh
- Bilateral incomplete or complete femoral diaphysis fractures
- Delayed fracture healing

#### Excludes

- Fractures of the femoral neck
- Intertrochanteric fractures with spiral subtrochanteric extension
- Periprosthetic fractures
- Pathological fractures associated with primary or metastatic bone tumors and miscellaneous bone diseases (e.g. Paget's disease, fibrous dysplasia)

Taken from: Shane E, Burr D, Abrahamsen B, et al.<sup>11</sup> Reproduced with permission of John Wiley & Sons, © 2014 American Society for Bone and Mineral Research.

1.8/100,000/year with 2 years of treatment to 113/100,000/year with 8–9.9 years of treatment.<sup>18</sup> Meier et al. reported an exposure of 5–9 years being associated with a greater risk of AFF OR of 117.1.<sup>16</sup> Schilcher et al. reported in 2014 that use of a bisphosphonate for over 4 years increased the relative risk to 126, with an absolute risk of 11/10,000 person years.<sup>19</sup>

The 2010 ASBMR task force report examined all the evidence and concluded that the incidence of AFF was very low, particularly in light of the large numbers of fractures that are prevented by bisphosphonate use, and also that a causal link to bisphosphonates had yetto be proven. Again in 2013 they concluded that there was still no evidence for a causal relationship, but that the "fairly consistent magnitude of association" is unlikely to be accounted for by confounders that may be currently unknown or unmeasured. Further weight is given to potential causality by evidence that stopping treatment with a bisphosphonate reduces the risk going forward of AFFs with a 70% reduction in AFFs one year after stopping therapy.<sup>19</sup>

It is worthy of note that AFFs have also been described in patients treated with denosumab (monoclonal antibody against receptor activator of nuclear factor kappa B ligand), which is also a potent inhibitor of bone resorption.<sup>20,21</sup> Incidence of AFF appears to be similar to that seen with bisphosphonate therapy, although no study has made a direct comparison between bisphosphonates and denosumab. Approximately 70% have a history of prodromal thigh or groin pain, 28% had bilateral fractures and bilateral radiographic abnormalities, and 26% had delayed healing; 34% had concomitant glucocorticoid use.<sup>10</sup>

It has been suggested that the risk of AFFs may be high in individuals taking glucocorticoids,<sup>22</sup> proton pump inhibitors,<sup>23</sup> and in patients with rheumatoid arthritis or diabetes. Other reported potential risk factors include genu varus, varus/bowed femur,<sup>24</sup> and collagen disease.<sup>25</sup>

The risks appear to be increased in patients of Asian origin. A recent paper showed an 8-fold increased risk in individuals from an Asian background.<sup>26</sup> In addition one study showed a particular increase in AFFs in individuals treated with a bisphosphonate with low bone mass (osteopenia) in comparison with those with osteoporosis.<sup>27</sup> A recent paper has reported two cases of AFF seen in patients where radiographs taken prior to bisphosphonate therapy showed localized cortical thickening, which raises the possibility that AFFs occur at the sites of pre-existing stress or insufficiency fractures.<sup>28</sup>

Although AFFs are associated with significant morbidity the mortality rates are significantly lower than seen in osteoporotic neck of femur fractures, with a one-year reported mortality of 2.4% in comparison to 9.6% among women aged 70–75 in a comparable Swedish cohort.<sup>29,30</sup>

## **PAT HOGENESIS**

A number of possible mechanisms have been put forward to explain the pathogenesis of these fractures. Currently this area remains largely unclear. There are commonalities between AFFs and stress fractures. A stress fracture is caused by abnormal loading of normal bone, whereas an insufficiency fracture is caused by normal loading of an abnormal bone. Both these types of fractures are most common in the lower limbs due to the increased loading. In a stress fracture microcracks appear that over time coalesce and without repair progress to a fracture. The current consensus of the ASBMR task force is that AFFs are stress or insufficiency fractures that progress over time.<sup>11</sup>

There have been long-standing concerns that by reducing bone turnover the bisphosphonates may lead to brittle bones. The features of a transverse fracture and the lack of comminution are features of fractures in brittle bones. Almost all biopsy studies in AFFs reveal reduced or absent osteoblasts and osteoclasts and little or no tetracycline doublelabeling, which would indicate suppression of bone remodeling.<sup>10</sup> This may be expected in patients taking a bisphosphonate, and not all biopsies were from the fracture site, with some being iliac crest biopsies. However, the suggestion is that bone turnover is suppressed, potentially causing insufficiency fractures under normal loading conditions.

Further theories have been put forward that include the effects of bisphosphonates on the collagen in the organic matrix of bone,<sup>31</sup> effects on angiogenesis,<sup>32</sup> the healing of fatigue fractures, and a reported influence of the lower limb geometry on the stress generated on the lateral aspect of the femoral cortex.<sup>33,34</sup>

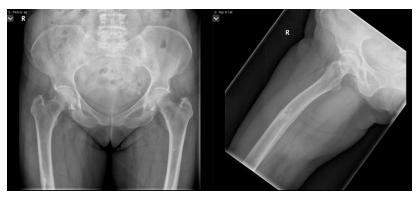

Figure 1. Radiograph Showing Incomplete Atypical Femoral Fracture of the Right Femur with Lateral Cortical Thickening.

#### **MANAGEMENT OF AFFS**

It appears that these AFFs are stress fractures that develop over time.<sup>35</sup> Initially one can identify a cortical bump that is thought to represent early periosteal thickening, then a transverse cortical lucency develops, which may progress to become a complete fracture.

More than half of the patients experience prodromal thigh/groin pain.<sup>9</sup> Health professionals need to be aware of AFF as a potential complication of BP use and the potential significance of thigh pain. Patients on BP (or other anti-resorptive drugs) should be routinely asked about thigh/groin pain, and patients should also be educated to be aware of these symptoms. If symptoms are reported then a plain radiograph of the femur should be obtained

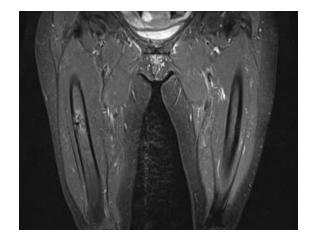

Figure 2. MRI Scan Showing Incomplete Atypical Femoral Fracture with Edema and a Lateral Fracture Line.

(Figure 1). If the radiograph has features to suggest incomplete fragility fractures, such as cortical thickening, then further imaging should be obtained. Ideally magnetic resonance imaging (MRI) should be performed, which allows assessment of a cortical fracture line, associated bone marrow edema, or hyperemia suggestive of a stress fracture (Figure 2). A cortical lucency would suggest an incomplete AFF, whereas purely edema would be more in keeping with a stress reaction. If MRI is not possible computerized tomography (CT) can also help and would detect fracture lines and new bone formation (Figure 3). In addition, incomplete fractures will be metabolically active on isotope bone scanning, although this will not demonstrate a fracture line.

It is essential that imaging of the contralateral femur, even if asymptomatic, is also carried out, as these fractures are often bilateral.

If an incomplete fracture is detected the BP should be stopped immediately. Patients should receive adequate calcium and vitamin D. If there is pain, then orthopedic intervention with intramedullary nailing is advisable to prevent progres-

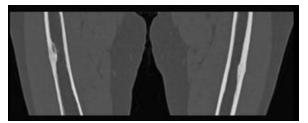

Figure 3. CT Scan Showing Bilateral Lateral Cortical Thickening.

sion to a complete fracture. If there is no pain, then management can be conservative with reduced weight-bearing for 2-3 months. If there is no improvement, then prophylactic nailing should be considered.<sup>11</sup>

Teriparatide (1-34 parathyroid hormone analogue, TPD) has been used as a treatment to improve fracture healing in cases of AFF. This is the only currently available anabolic agent for bone. Systematic review has shown positive outcomes for fracture healing with the use of TPD after AFF.<sup>36</sup> Histology shows increased bone formation in patients treated with TPD for AFFs.<sup>37</sup> Although no randomized controlled trial data are currently available for TPD it seems reasonable to try in patients who fail to heal with conservative therapy. There is an ongoing randomized controlled trial to evaluate this treatment formally.

There are two reported cases of strontium ranelate being used and improving fracture healing.<sup>3839</sup> Recent warnings about cardiovascular risk may preclude this, but short-term use may be helpfulin some individuals, particularly in health economies where it may be difficult to get access to TPD. There is also one reported case in the literature of TPD being used on a weekly rather than daily basis and improving fracture healing, which may be more cost-effective.<sup>40</sup> In addition one case has been reported of the use of low-intensity pulsed ultrasound, which may prove helpfulin patients in whom TPD is contraindicated (e.g. those with malignancy).<sup>41</sup>

After an AFF the options for treatment of osteoporosis are TPD or ralox efine (selective estrogen receptor modulator); these have not been associated with AFF and are not anti-resorptive in mode of action.

#### **PREVENTION OF AFFS**

These rare complications and others such as osteonecrosis of the jaw have led to a change in practice with regard to long-term BP therapy. It is now advised that BP therapy should be regularly reviewed with the aim of stopping treatment in patients who no longer require it and thereby reducing the risk of complications of long-term treatment. The optimal duration of treatment with a BP is not known.

Bisphosphonates strongly adhere to hydroxyapatite on the bone surface and therefore have a persistent effect even when therapy is stopped. Two published studies have evaluated the long-term use of BPs. The FLEX study was a 5-year extension of the pivotal fracture prevention study with alendronate and showed a perseverance of fracture risk reduction for 2 years after a 5-year course of treatment.<sup>4</sup> An extension of the HORIZON study compared the use of 3 years of intravenous zoledronic acid and stopping treatment, with 6 years of continuous therapy.<sup>42</sup> It showed that 3 years of treatment gives fracture risk reduction for a further 3 years. This evidence for an ongoing effect of treatment, even when it is stopped, and the risks of longterm side effects have led to the concept of a "drug holiday."

The UK National Osteoporosis Guideline Group (NOGG) advises a treatment review after 5 years of treatment with oral BPs and 3 years of treatment with zoledronic acid.43 They recommend continued treatment in those at high risk, for which they give the examples of: aged 75 or more, previous hip/ vertebral fracture, glucocorticoids at a dose of  $\geq$ 7.5mg daily. The ASBMR has also published a taskforce report on managing osteoporosis patients after long-term BP therapy and recommend that high-risk older women with a low hip T-score or high fracture risk should continue on treatment.44 The UK NOGG also recommend a review of treatment in those who sustain one or more fractures when receiving therapy (after checking >80% compliance) and also recommend treatment is continued in patients where the total hip or femoral neck T-score is below -2.5.

The ASBMR suggest that for those women not at high fracture risk after 3–5 years of treatment a drug holiday of 2–3 years could be considered with periodic reassessment, and NOGG state that if treatment is stopped fracture risk should be reassessed if a patient has a new fracture or after 2 years if no fracture occurs. In the case of zoledronic acid 3 years of treatment should be sufficient for the majority of patients.

The United States Food and Drug Administration have added to the "warning and precautions" regarding bisphosphonates and AFFs, advising that patients on bisphosphonates should be reassessed after 3–5 years of therapy.

The ASBMR long-term BP taskforce report makes the valid point that it is unlikely that there will be further future studies to address the question of long-term BP use and therefore we are unlikely to have further data available to make definitive recommendations.<sup>44</sup> Evidence suggests that stopping a BP will have an influence on the risk of AFF. Schilcher et al. reported on a Swedish cohort of 45 women with confirmed AFFs who then stopped bisphosphonates.<sup>19</sup> They reported that the risk fell by 70% each year after stopping therapy with the most dramatic risk reduction in the first year. However, it is worth noting that these analyses were based on 46 AFF events with only four occurring after the first year. There was only short-term follow-up, which may lead to the derived estimates being overestimated.

Data from the Kaiser Database suggests that if BP is stopped soon after an AFF then only 20% will fracture the contralateral femur as opposed to 50% if the BP is continued for 3 years after AFF.<sup>45</sup>

## CONCLUSIONS

Atypical femoral fractures (Figure 4) are rare, but the evidence when taken as a whole does suggest that their incidence is significantly increased in patients treated with BP therapy. The relative risk may be high, but the absolute risk is low. For the vast majority of patients the reduction in risk of osteoporotic fracture with treatment vastly outweighs the risks of rare side effects such as AFFs. However, BP therapy should be regularly reviewed, particularly after 5 years, and only continued in those patients deemed to be at high risk. Patients who complain of thigh or groin pain must be investigated for potential incomplete fractures and managed appropriately, in particular having their anti-resorptive therapy stopped. Health professionals need to be aware of risks, but it is important that

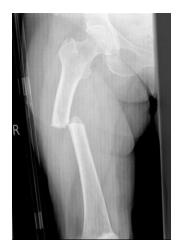

Figure 4. Atypical Femoral Fracture of the Right Femur.

the comparative risks of treatment versus lack of treatment are conveyed to patients.

## REFERENCES

- 1. NIH Consensus Development Panel on Osteoporosis Prevention, Diagnosis and Therapy. Osteoporosis prevention, diagnosis, and therapy. JAMA 2001; 285:785–95. <u>Full Text</u>
- 2. Hernlund E, Svedbom A, Ivergard M, et al. Osteoporosis in the European Union: medical management, epidemiology and economic burden. A report prepared in collaboration with the International Osteoporosis Foundation (IOF) and the European Federation of Pharmaceutical Industry Associations (EFPIA). Arch Osteoporos 2013;8:136. Full Text
- 3. U.S. Department of Health and Human Services. Bone health and osteoporosis: a report of the surgeon general. Rockville, MD: U.S. Department of Health and Human Services, Office of the Surgeon General; 2004.
- 4. Black DM, Delmas PD, Eastell R, et al. Once-yearly zoledronic acid for treatment of postmenopausal osteoporosis. N EnglJ Med 2007;356:1809–22. Full <u>Text</u>
- 5. Black DM, Schwartz AV, Ensrud KE, et al. Effects of continuing or stopping alendronate after 5 years of treatment: the Fracture Intervention Trial Long-term Extension (FLEX): a randomized trial. JAMA 2006;296:2927–38. Full Text
- Chesnut CH 3rd, Skag A, Christiansen C, et al. Effects of oral ibandronate administered daily or intermittently on fracture risk in postmenopausal osteoporosis. J Bone Miner Res 2004;19:1241–9. Full Text
- 7. Harris ST, Watts NB, Genant HK, et al. Effects of risedronate treatment on vertebral and nonvertebral fractures in women with postmenopausal osteoporosis: a randomized controlled trial. Vertebral Efficacy with Risedronate Therapy (VERT) Study Group. JAMA 1999;282:1344–52. Full Text
- Ly les KW, Colon-Emeric CS, Magaziner JS, et al. Zoledronic acid in reducing clinical fracture and mortality after hipfracture. N Engl J Med 2007;357: 1799–809. Full Text
- 9. Odvina CV, Zerwekh JE, Rao DS, Maalouf N, Gottschalk FA, Pak CY. Severely suppressed bone turnover: a potential complication of alendronate therapy. J Clin Endocrinol Metab 2005;90:1294–301. <u>Full</u> <u>Text</u>
- Shane E, Burr D, Ebeling PR, et al. Atypical subtrochanteric and diaphyseal femoral fractures: report of a task force of the American Society for Bone and Mineral Research. J Bone Miner Res 2010;25:2267– 94. <u>Full Text</u>

- 11. Shane E, Burr D, Abrahamsen B, et al. Atypical subtrochanteric and diaphyseal femoral fractures: second report of a task force of the American Society for Bone and Mineral Research. J Bone Miner Res 2014;29:1–23. Full Text
- 12. Tan SC, Koh SB, Goh SK, Howe TS. Atypical femoral stress fractures in bisphosphonate-free patients. Osteoporos Int 2011;22:2211–12. <u>Full Text</u>
- 13. Feldstein AC, Black D, Perrin N, et al. Incidence and demography of fem ur fractures with and without atypical features. J Bone Miner Res 2012;27:977–86. Full Text
- 14. Shkolnikova J, Flynn J, Choong P. Burden of bisphosphonate-associated femoral fractures. ANZ J Surg 2013;83:175–81. <u>Full Text</u>
- 15. Schilcher J, Michaelsson K, Aspenberg P. Bisphosphonateuse and atypical fractures of the femoral shaft. N EnglJ Med 2011;364:1728–37. Full Text
- Meier RP, Perneger TV, Stern R, Rizzoli R, Peter RE. Increasing occurrence of atypical femoral fractures associated with bisphosphonate use. Arch Intern Med 2012;172:930–6. <u>Full Text</u>
- 17. Lee S, Yin RV, Hirpara H, et al. Increased risk for atypical fractures associated with bisphosphonate use. Fam Pract 2015;32:276–81. <u>Full Text</u>
- 18. Dell RM, Adams AL, Greene DF, et al. Incidence of atypical nontraumatic diaphy seal fractures of the fem ur. J Bone Miner Res 2012;27:2544–50. <u>Full Text</u>
- 19. Schilcher J, Koeppen V, Aspenberg P, Michaelsson K. Risk of atypical femoral fracture during and after bisphosphonate use. N Engl J Med 2014;371:974–6. <u>Full Text</u>
- 20. Paparodis R, Buehring B, Pelley EM, Binkley N. A case of an unusual subtrochanteric fracture in a patient receiving denosumab. Endocr Pract. 2013;19: e64–8. <u>Full Text</u>
- 21. Schilcher J, Aspenberg P. Atypical fracture of the femurin a patient using denosumab--a case report. Acta Orthop 2014;85:6–7. <u>Full Text</u>
- 22. Girgis CM, Sher D, Seibel MJ. Atypical femoral fractures and bisphosphonate use. N Engl J Med 2010;362:1848–9. <u>Full Text</u>
- 23. Giusti A, Hamdy NA, Papapoulos SE. Atypical fractures of the femur and bisphosphonate therapy : a systematic review of case/case series studies. Bone 2010;47:169–80. <u>Full Text</u>
- 24. Hagen JE, Miller AN, Ott SM, et al. Association of atypical fem oral fractures with bisphosphonate use by patients with varus hip geometry. J Bone Joint Surg Am 2014;96:1905–9. <u>Full Text</u>

- 25. Saita Y, Ishijima M, Mogami A, et al. The incidence of and risk factors for developing atypical femoral fractures in Japan. J Bone Miner Metab 2015;33:311–18. <u>Full Text</u>
- 26. Lo JC, Hui RL, Grimsrud CD, et al. The association of race/ethnicity and risk of atypical femur fracture among older women receiving or al bisphosphonate therapy. Bone 2016;85:142–7. <u>Full Text</u>
- 27. Schneider JP, Hinshaw WB, Su C, Solow P. Atypical fem ur fractures: 81 in dividual personal histories. J Clin Endocrinol Metab 2012;97:4324–8. <u>Full Text</u>
- Iizuka Y, Takechi R, Iizuka H, Omodaka T, Takagishi K. Localized cortical thickening of the femoral diaphysis captured on an X-ray before alendronate therapy in two cases of atypical femoral fracture. Skeletal Radiol 2016;45:1403–7. <u>Full Text</u>
- 29. Kharazmi M, Hallberg P, Schilcher J, Aspenberg P, Michaelsson K. Mortality after atypical femoral fractures: a cohort study. J Bone Miner Res 2016;31: 491–7. <u>Full Text</u>
- Farahmand BY, Michaelsson K, Ahlbom A, Ljunghall S, Baron JA; Swedish Hip Fracture Study Group. Survival after hip fracture. Osteoporos Int 2005;16: 1583–90. <u>Full Text</u>
- Boskey AL, Spevak L, Weinstein RS. Spectroscopic markers of bone quality in alendron ate-treated postmenopausal women. Osteoporos Int 2009;20:793– 800. <u>Full Text</u>
- 32. Wood J, Bonjean K, Ruetz S, et al. Novel antiangiogenic effects of the bisphosphonate com pound zoledronic acid. J Pharmacol Exp Ther 2002;302:1055– 61. <u>Full Text</u>
- 33. Barrett GR, Brown TD. Femoral tunnel defect filled with a synthetic dowel graft for a single-staged revision anterior cruciate ligament reconstruction. Arthroscopy 2007;23:796 e1–4.
- 34. Sasaki S, Miyakoshi N, Hongo M, Kasukawa Y, Shimada Y. Low-energy diaphyseal femoral fractures associated with bisphosphonate use and severe curved femur: a case series. J Bone Miner Metab 2012;30:561–7. <u>Full Text</u>
- 35. Schilcher J, Aspenberg P. Incidence of stress fractures of the femoral shaft in women treated with bisphosphonate. Acta Orthop 2009;80:413–15. <u>Full Text</u>
- 36. Im GI, Lee SH. Effect of teriparatide on healing of atypical femoral fractures: a systemic review. J Bone Metab 2015;22:183–9. Full Text
- 37. Miller PD, McCarthy EF. Bisphosphonate-associated atypical sub-trochanteric fem ur fractures: paired bone biopsy quantitative histomorphometry before

and after teriparatide administration.Semin Arthritis Rheum 2015;44:477–82. <u>Full Text</u>

- 38. Lampropoulou-Adamidou K, Tournis S, Balanika A, et al. Sequential treatment with teriparatide and strontium ranelate in a postmenopausal woman with atypical fem oral fractures after long-term bisphosphonate administration. Hormones (Athens) 2013; 12:591–7. <u>Full Text</u>
- 39. Carvalho NN, Voss LA, Almeida MO, Salgado CL, Bandeira F. Atypical femoral fractures during prolonged use of bisphosphonates: short-term responses to strontium ranelate and teriparatide. J Clin Endocrinol Metab 2011;96:2675–80. Full Text
- 40. Fukuda F, Kurinomaru N, Hijioka A. Weekly teriparatide for delayed unions of atypical subtrochanteric fem ur fractures. Biol Ther 2014;4:73–9. <u>Full Text</u>
- 41. Arakawa S, Saito M, Kubota M, et al. Applying lowintensity pulsed ultrasounds (LIPUS) to a zoledronate-associated atypical femoral shaft fracture without cessation of zoledronate therapy for 3 years follow up: a case report. Clin Cases Miner Bone Metab 2015;12:269–72. <u>Full Text</u>

- Black DM, Reid IR, Boonen S, et al. The effect of 3 versus 6 years of zoledronic acid treatment of osteoporosis: a randomized extension to the HORIZON-Piv otal Fracture Trial (PFT). J Bone Miner Res 2012; 27:243-54. <u>Full Text</u>
- 43. Compston J, Bowring C, Cooper A, et al. Diagnosis and management of osteoporosis in postmenopausal wom en and older men in the UK: National Osteoporosis Guideline Group (NOGG) update 2013. Maturitas 2013;75:392–6. <u>Full Text</u>
- 44. Adler RA, El-Hajj Fuleihan G, Bauer DC, et al. Managing osteoporosis in patients on long-term bisphosphonatetreatment: report of a task force of the American Society for Bone and Mineral Research. J Bone Miner Res 2016;31:16–35. <u>Full Text</u>
- 45. Dell RM, Greene D, Tran D. Stopping bisphosphonate treatment decreases the risk of having a second atypical femoral fracture. Paper presented at: American Academy of Orthopaedic Surgeons (AAOS) Annual Meeting 2012 Feb 7 −11; San Francisco, CA, USA.